



A. Khalil

Homme de 56 ans

Toux persistante

Radiographie thoracique

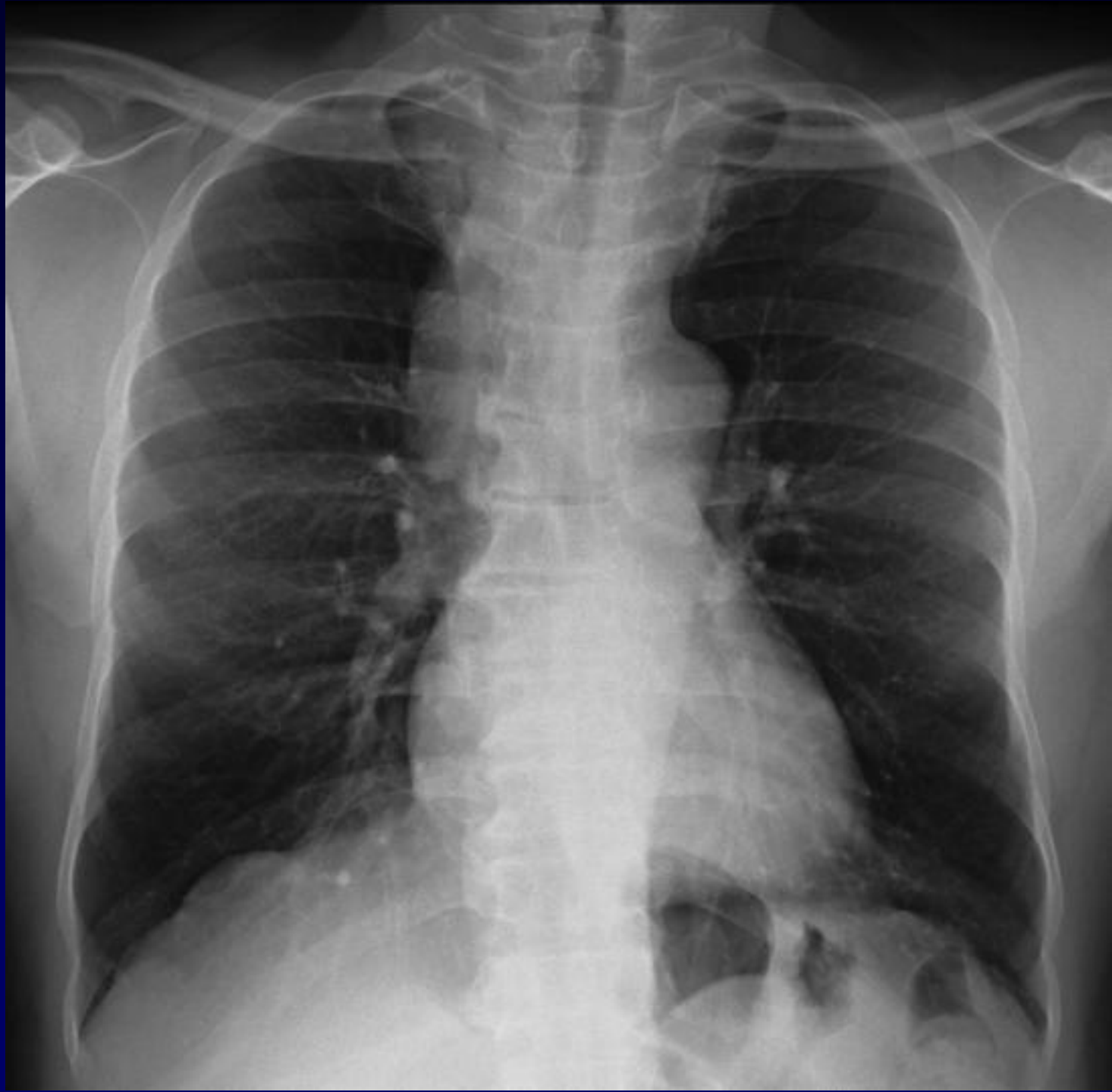

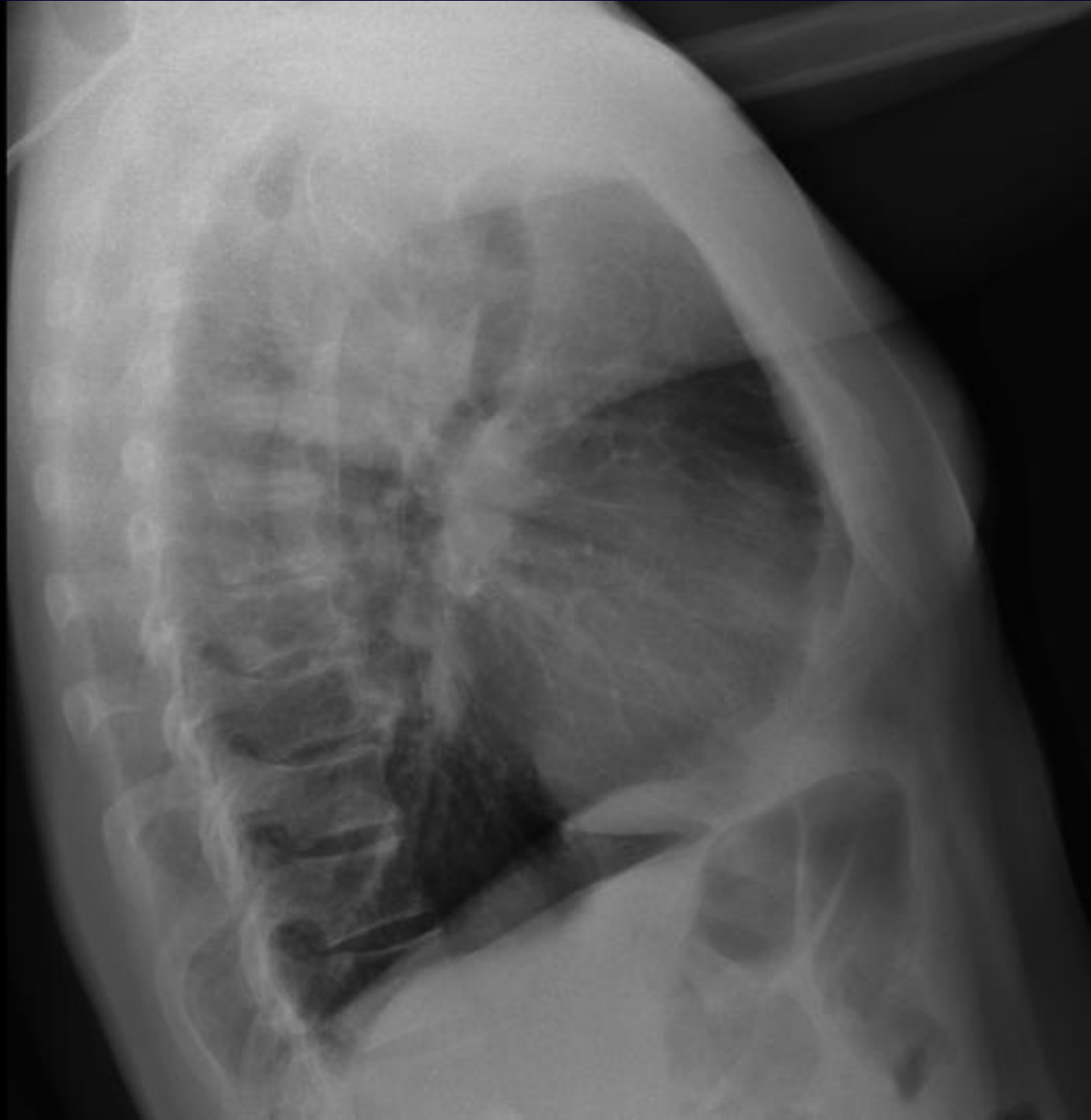

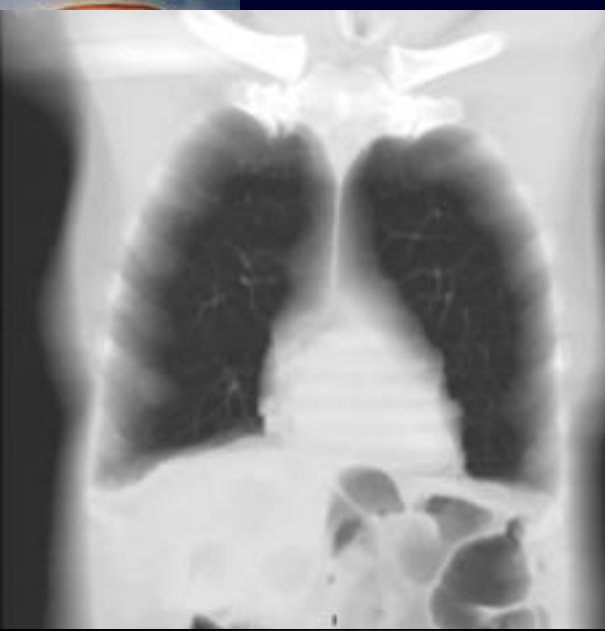

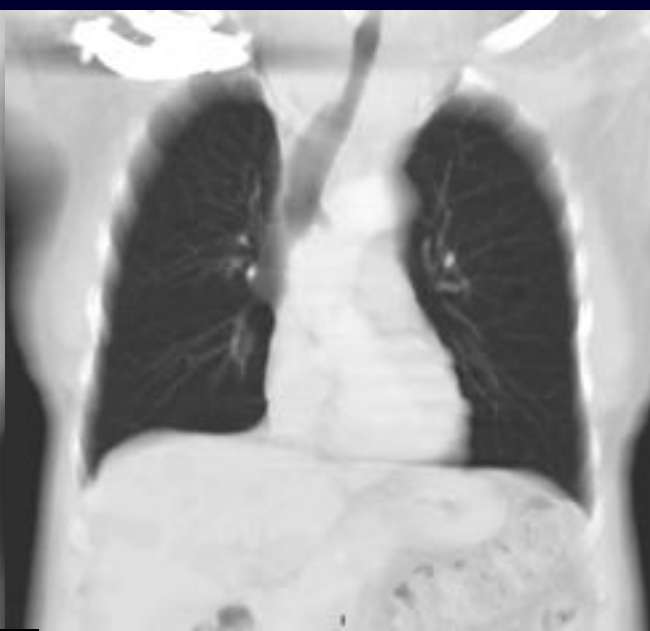

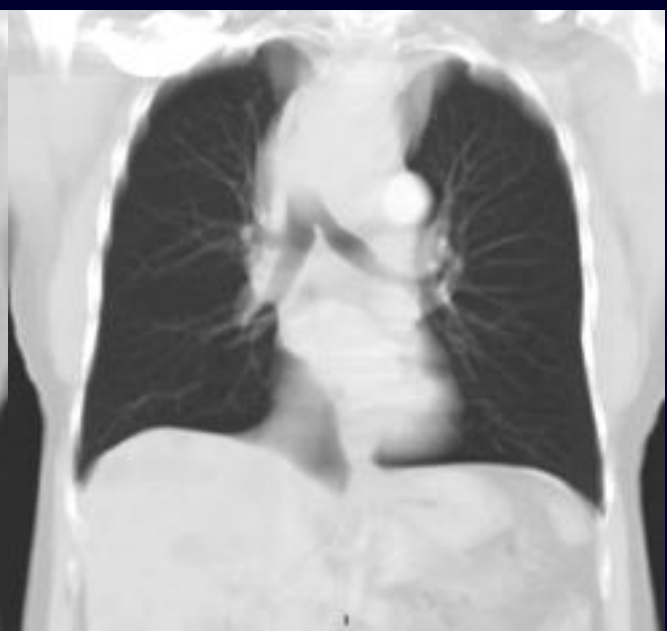

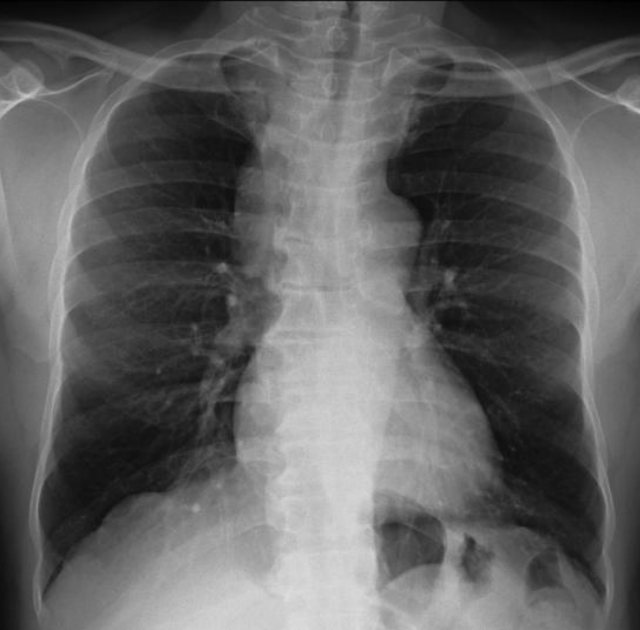

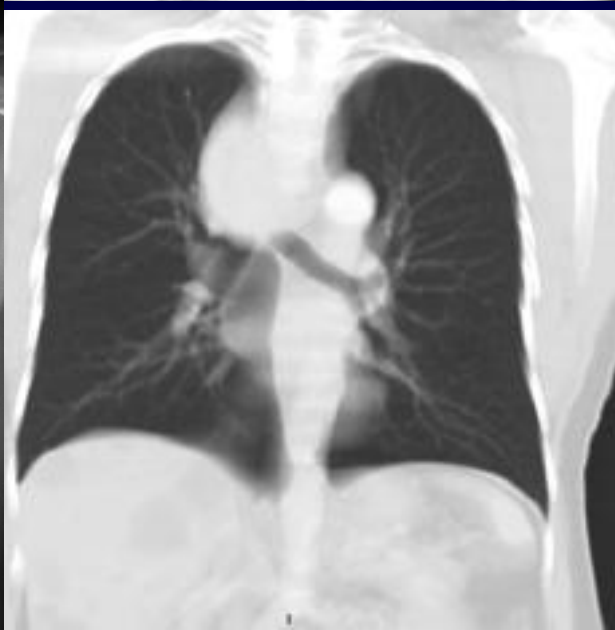

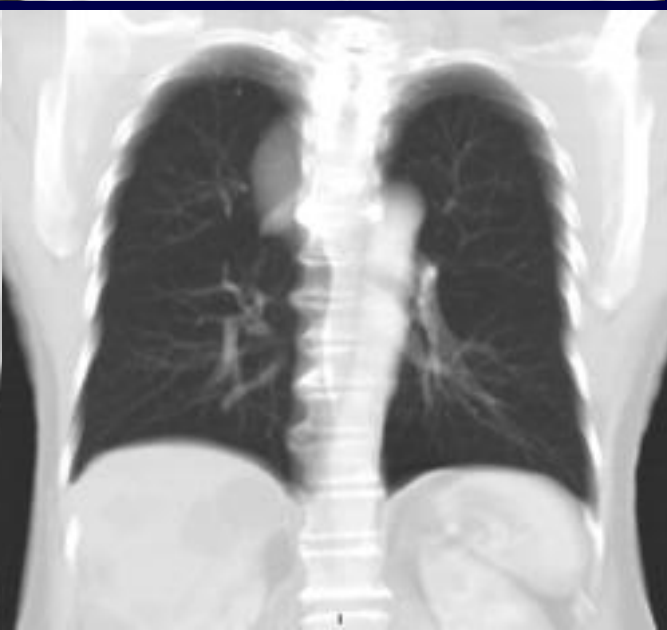

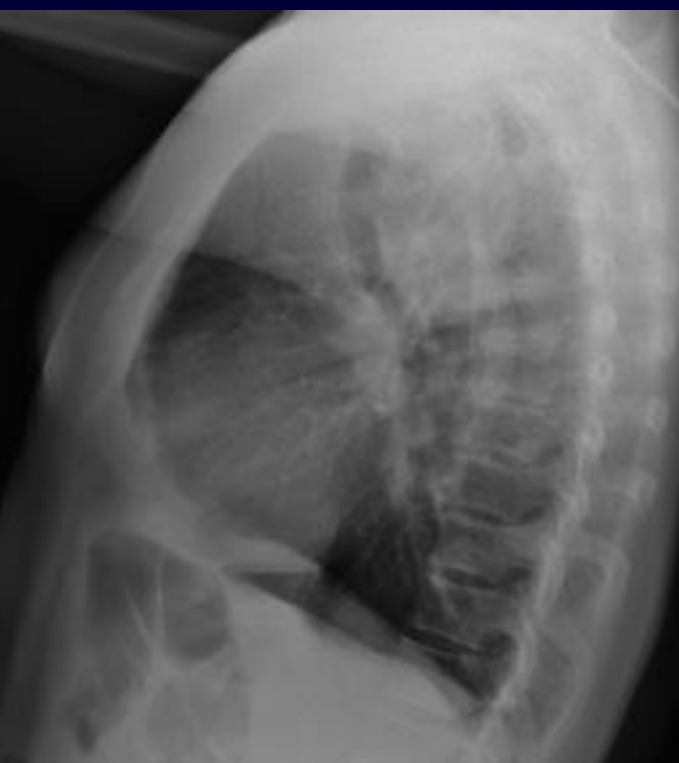

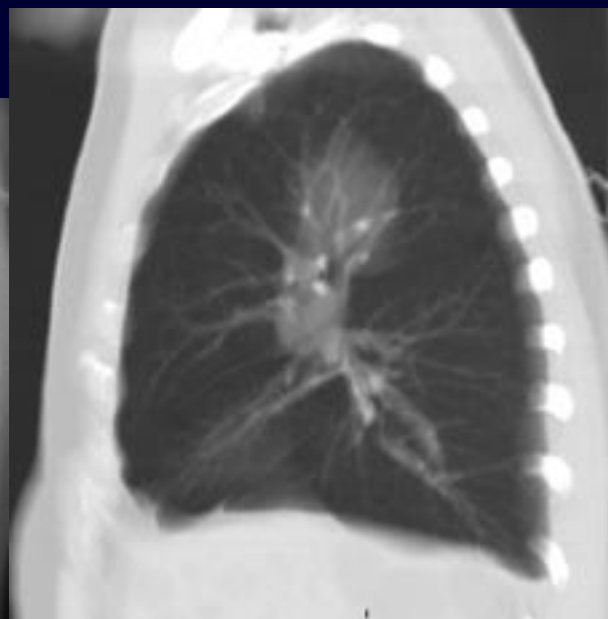

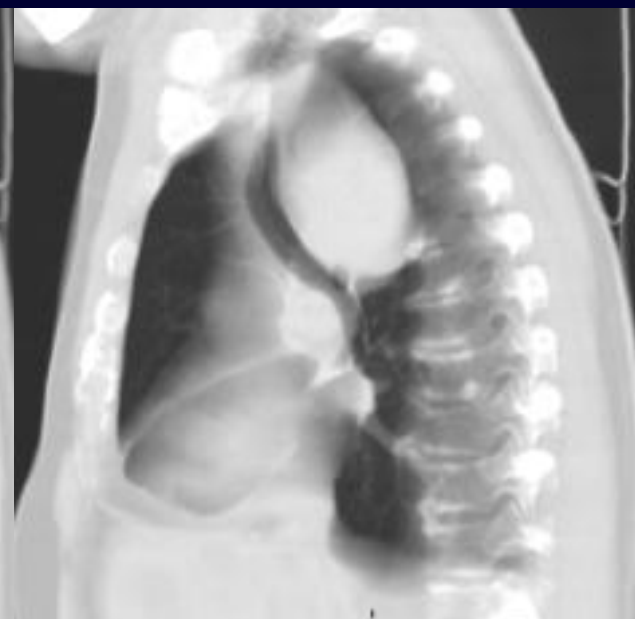

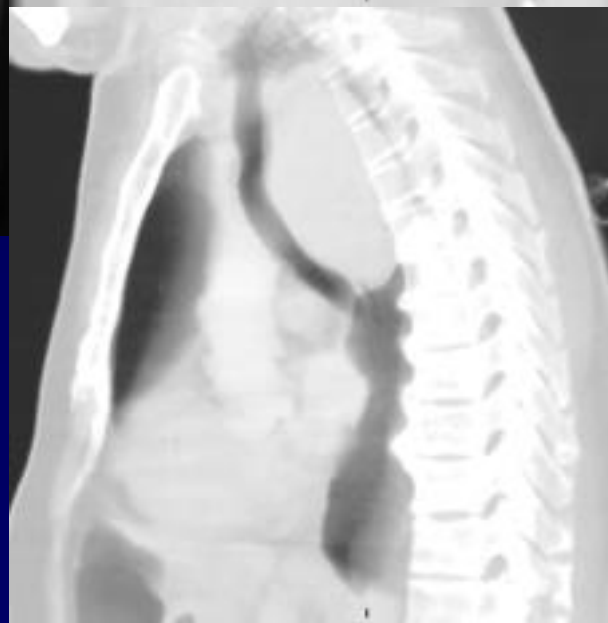

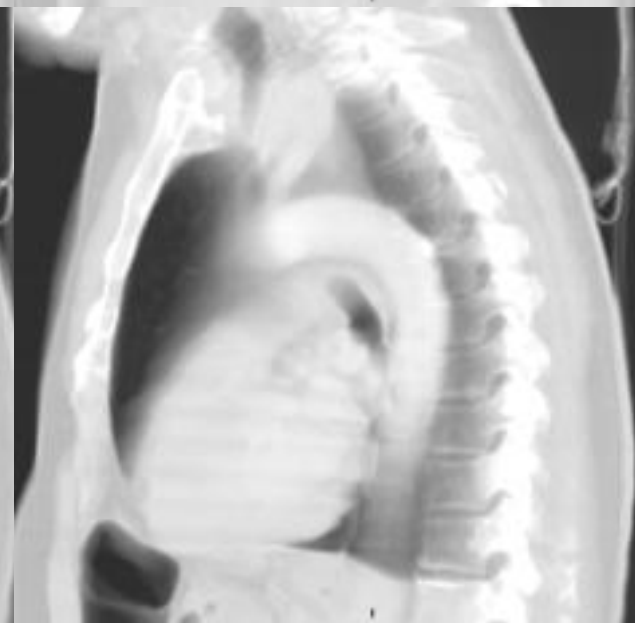

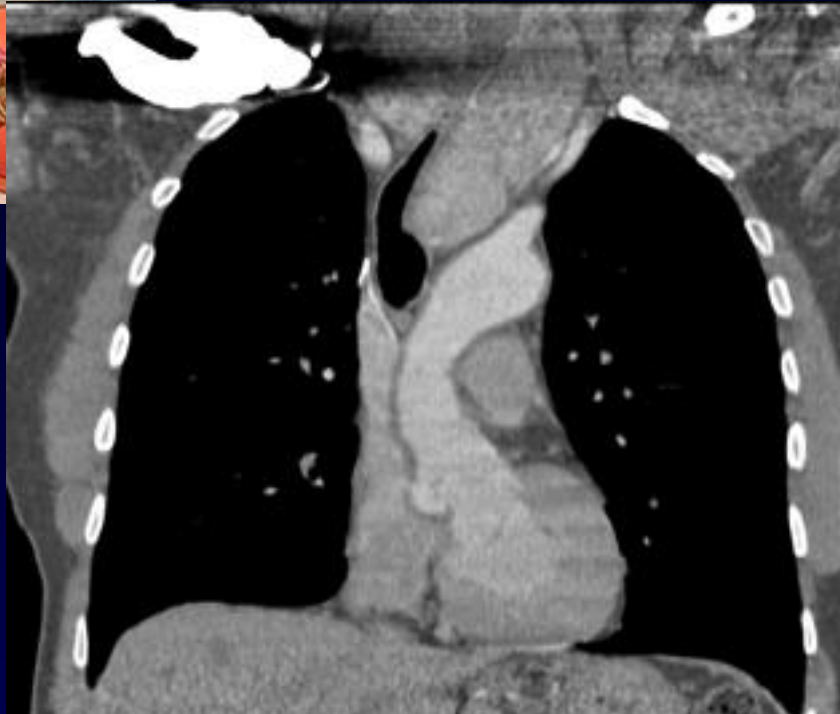

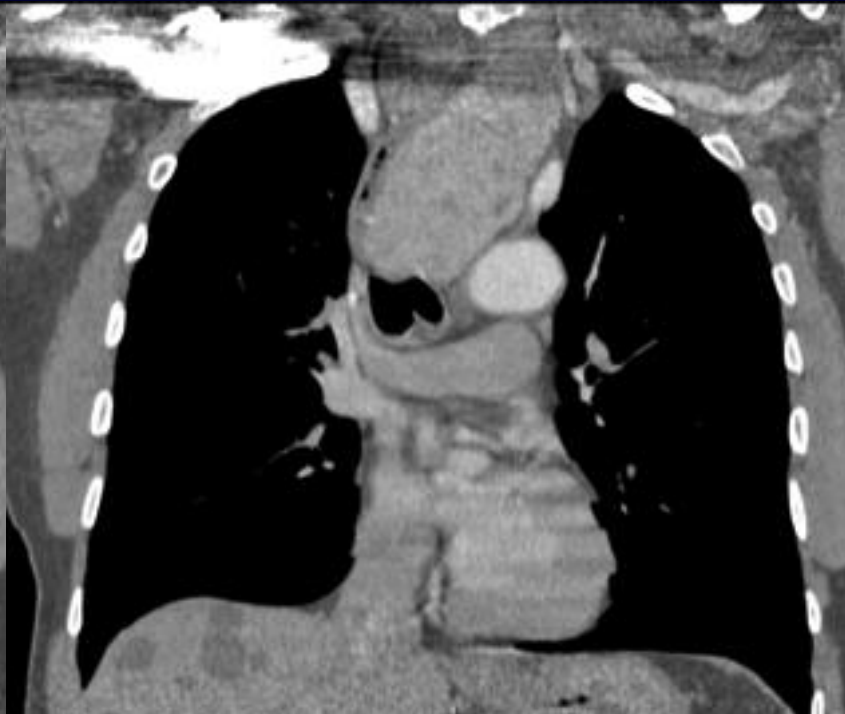

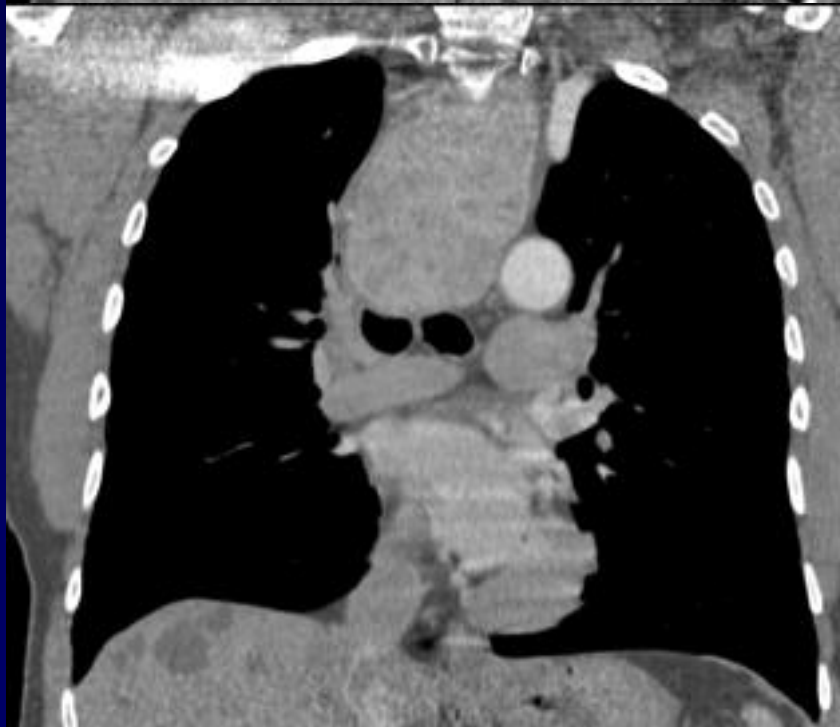

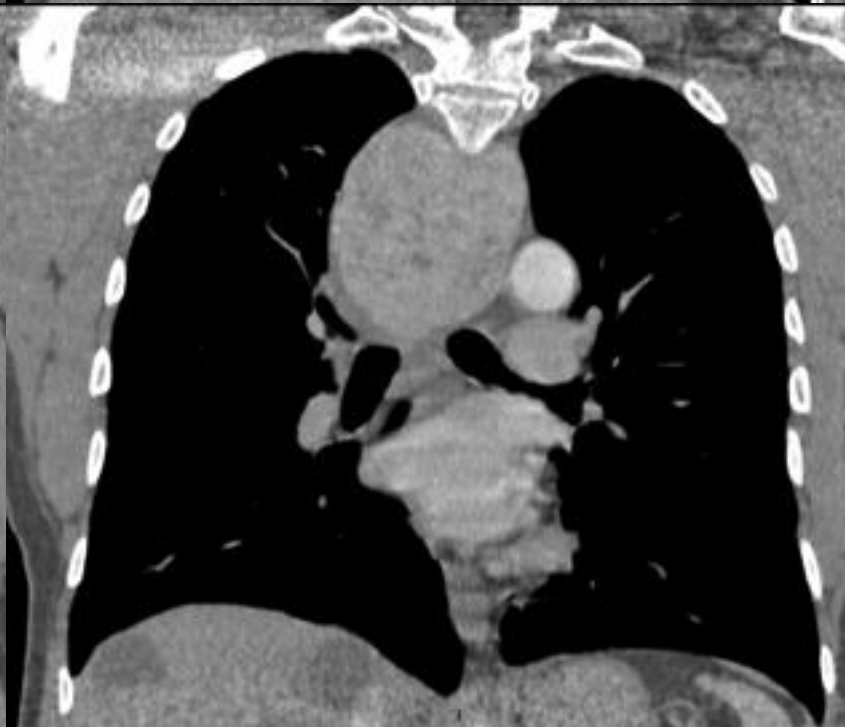

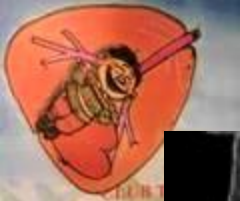

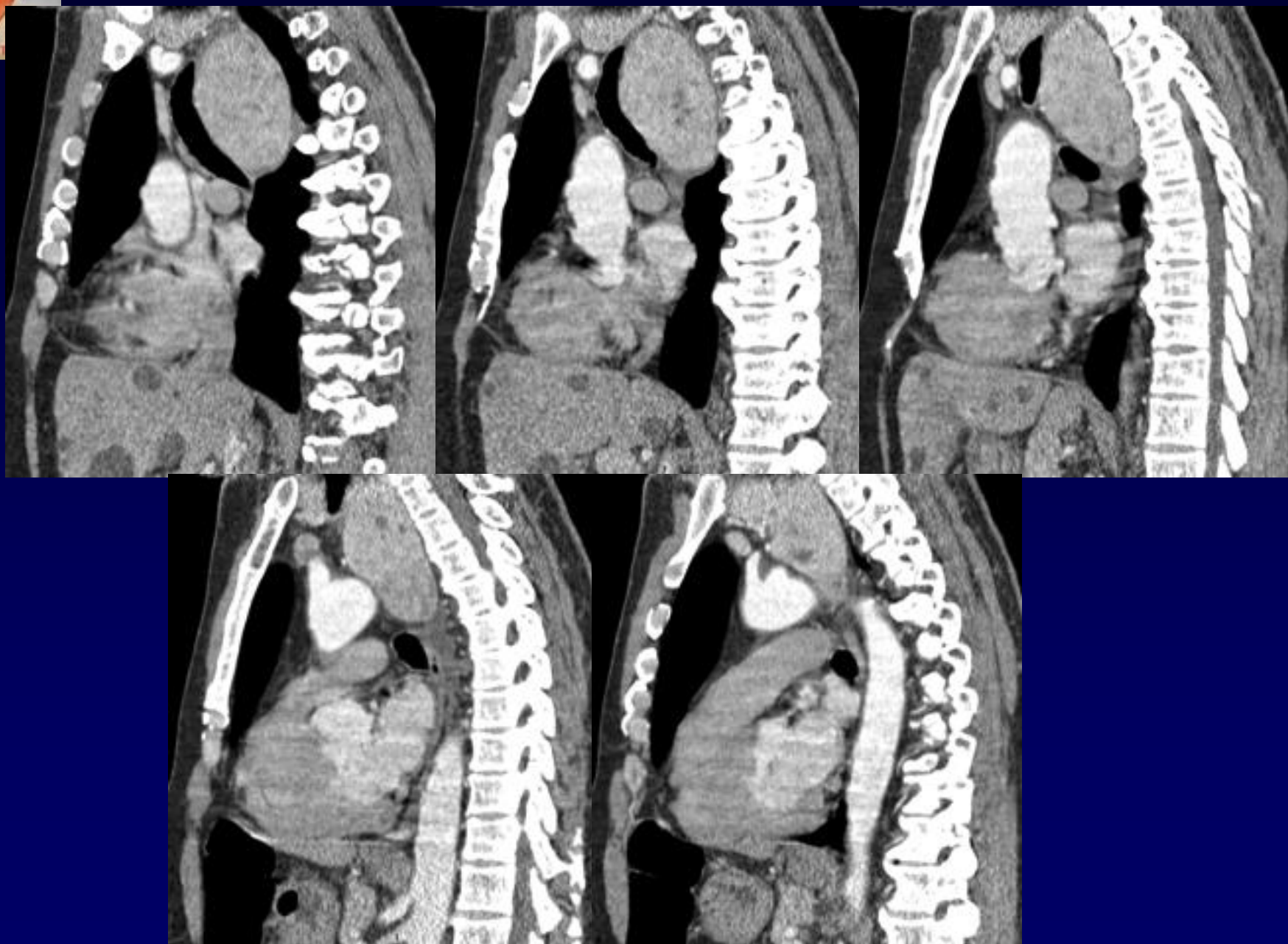

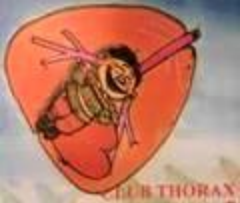

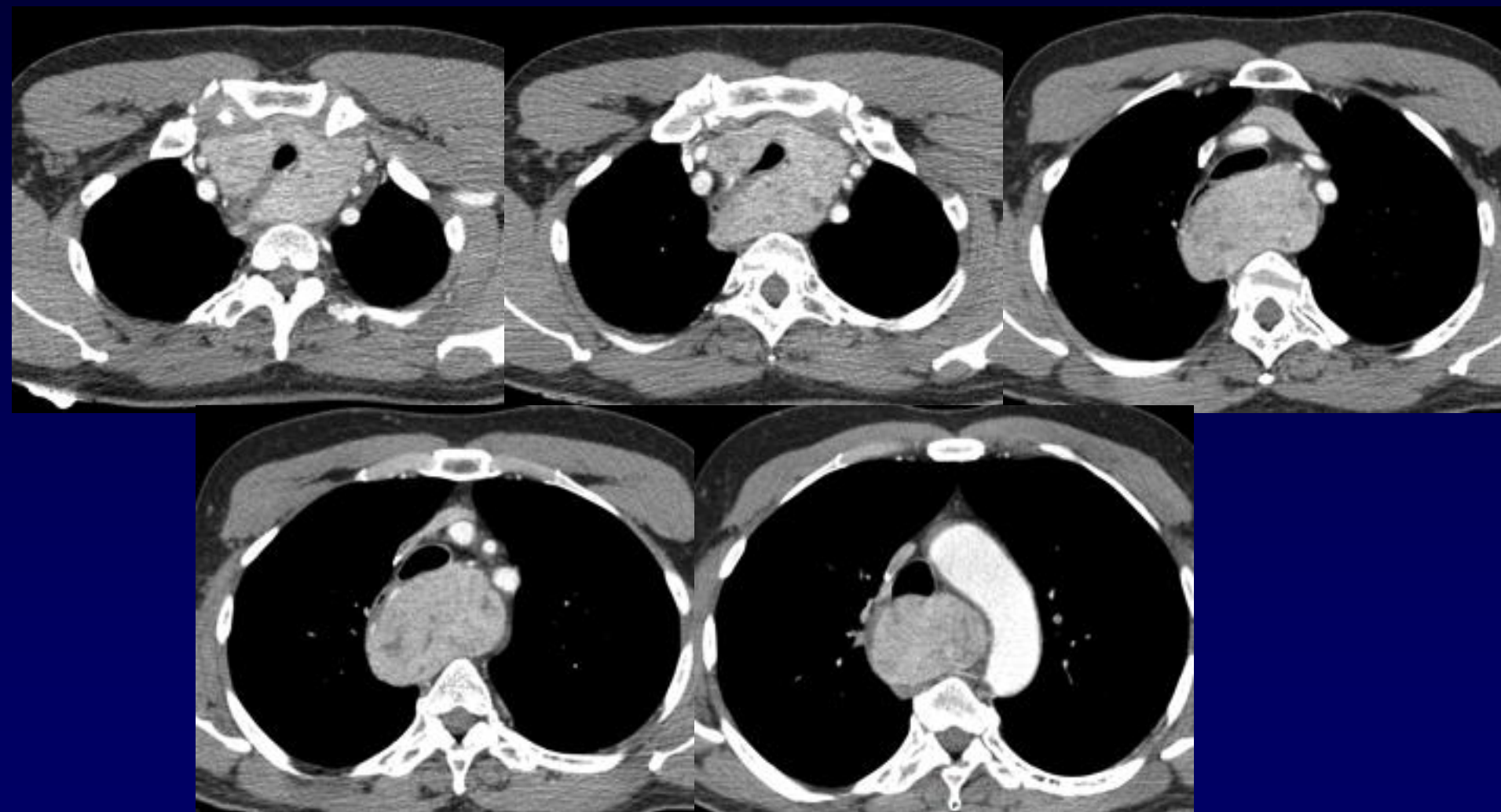

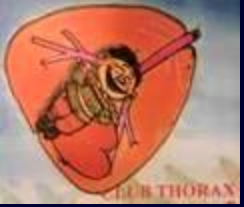

Diagnostic ?



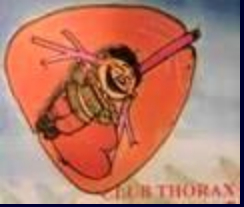

Diagnostic

Goître thyroïdien plongeant d'origine gauche.

Refoulement de la trachée vers la droite